

**Posters Presented during the 57th National Conference of Anatomical Society
of India, 2009 held at KLE University's
Jawharlal Nehru Medical College, Belgaum.**

1. Bilateral Anomalous Branches of Axillary artery & Anastomosis Between Branches brachial artery

Prakash B.S.

Dr. B. R. Ambedkar Medical College, K.G.Halli, Bengaluru. Karnataka.

2. Incidence of Emissary Sphenoidal Foramen of Vesalius

Prakash B. S., Padmalatha K, B. R. Ramesh.

Dr. B. R. Ambedkar Medical College, K.G.Halli, Bengaluru. Karnataka.

3. Neural And Muscular Variations In The Front Of The Forearm

Vinay Kulkarni, Shakunthala R Pai, Kumar M. R. Bhat
Kasturba Medical College, Manipal University, Manipal.

4. Anomalous Formation Of The Median Nerve And Its Abnormal Relations With Axillary Vessels

Shalini, Shakunthala R Pai, Kumar M R Bhat

Kasturba Medical College, Manipal University, Manipal

5. Metopism

Balachandra N, Prakash B. S., Padmalatha K, B. R. Ramesh

Dr. B. R. Ambedkar Medical College, K.G.Halli, Bengaluru, Karnataka

6. Abnormal Lateral Cutaneous Nerve Of Thigh - A Case Report

Hirak Das, Ravichandran. D, Major Anand,
Muthukumaravel

VMKV Medical College, Salem

7. Fused Cervical Vertebrae - A Case Report

Himamoni Deka, H. Bayan

Gauhati Medical College, Indrapur, Guwahati.

8. An Abnormal Lumbar Vertebrae – A Case Report

Debabani Bora, H. Bayan.

Gauhati Medical College, Guwahati

9. Anomalous Right Subclavian Artery - A Case Report.

Seema Garg, S. Shrivastava, B. Tiwari, A. Julka.

M G M Medical College, Indore MP

10. Extensive Cleavage Of Tendon & Belly Of Flexor Digitorum Profundus - Flexor Indicis Profundus - A Case Report

Prathap Kumar. J, Padmalatha.K, Balachandra.N, B. R. Ramesh

Dr. B. R. Ambedkar Medical College, K.G.Halli, Bengaluru, Karnataka.

11. Anencephaly - A Case Report.

Geethanjali B. S, Shashirekha, Jayanthi. V, Prachikala, Sujatha Prabhu, Willima, Prakash, Nirmala Devi, Betty. Vydehi Institute of Medical Sciences & Research Centre

12. Ostium Maxillare Accessorium – A Morphologic Study

Manjula P, Manjunath KY, Roopa R

St. John's Med. Coll., Bangalore

13. Common Hepato-Spleno-Mesenteric Trunk- A Case Report

Venumadhav Nelluri, Sreedhar Varma, Narendra Pamidi

Melaka Manipal Medical College, Manipal, Karnataka
*M.R Medical College, Gulbarga, Karnataka, India.

14. Bilateral Variation Of Brachial Artery Division - A Case Report

Syed Nazeer Ahmed, M. J. Phukon, Rupshikha Dutta.

PIMS, Nagunor, Karimnagar, A.P

15. Spondylitis Ossificans Ligamentosa Of Lumbar Vertebrae – A Case Report

Najma Mobin, G.Sarawathi, N.M.Shama Sundar

JSS Medical College, Mysore – 570 015.

16. Variations In Extensor Indicis Muscle

Nita Fatturam Gathe, **D.S.Joshi**.

Govt. Medical College, Miraj, (Maharashtra).

17. Supreme Turbinate And Its Applied Importance

Gayatri Kasat, S.S.Hattangdi

T. N. Medical College & B. Y. L. Nair Ch. Hospital, Mumbai

18. Abnormal Origin Of Left Vertebral Artery From Arch Of Aorta - A Case Report

Padmalatha. K, Prakash B S, B. R. Ramesh

Dr. B. R. Ambedkar Medical College, K.G.Halli, Bengaluru, Karnataka.

19. Dissection of Pulleys Of Flexor Sheath

Kishor .D. Khushale

Seth GS Medical College, Parel, Mumbai

20. Age Changes Of The Mandibular Condyle

Tribeni Medhi, H.Bayan

Gauhati Medical College and Hospital, Guwahati, Assam

21. Ancient Methods Of Cadaveric Preservation

Sangeeta S. Kotrannavar, V.S. Shirol, P.S. Jevoor,
M.V. Ravishankar.

J N Medical College, KLE University, Belgaum.

**22. Inter-communication Between Musculocutaneous
And Median Nerve In Arm: A Case Report.**

V. K. Gujar, A. Shymal, Pradeep Bokariya, A. M. Tarnekar,
I. V. Ingole.

MGIMS Sevagram, Wardha.

**23. Bilateral Presence Of Accessory Heads Of
Sternocleidomastoid Muscle: A Case Report.**

*Joshi S.D., *Joshi S. S., **Gunnal S.A.**

Pravara Institute of Medical Sciences, Loni, Maharashtra.

*Sri Arbindo Inst. of Med. Sc., Indore

**24. High Bifurcation Of Brachial Artery In The Arm – A
Case Report.**

Sandhya. B. Mamatha Y, B. R. Ramesh

Dr. B. R. Ambedkar Medical College, K.G.Halli, Bengaluru,
Karnataka

25. Variations In Openings Of Common Bile Duct

J. Rajguru, Dr. R. R Fulzele

Jawaharlal Nehru Medical College Sawangi (M) Wardha,
Maharashtra

**26. Variations In Pattern Of Superficial Veins Of Cubital
Fossa**

Sushil Jiwane, R. R. Fulzele

Jawaharlal Nehru Medical College Sawangi (M) Wardha,
Maharashtra

**27. Unilateral Higher Termination Of The Brachial
Artery With Unusual Branching**

Muthuvel D. M. Mani, Karanth S. S., Kumar MR Bhat

Kasturba Medical College, Manipal University, Manipal

**28. The Ventriculo-Hemispheric Ratio Of The Brain In
Various Disorders By Computerised Tomography**

Medora C. D'souza Dias, P. E. Natekar

Goa Medical College, Bambolim, Goa

29. An Anomalous Extensor Of The Index Finger

Umesan K.G., V. M. Kurshid

Govt Medical College Trivandrum

30. Incidence Of Third Head Of Biceps Brachii Muscle

Prakash B.S., Padmalatha K, Prathap Kumar J, B. R.
Ramesh.

Dr. B. R. Ambedkar Medical College, K.G.Halli, Bengaluru.
Karnataka.

31. Aplasia Of Right Lung – A Case Report

Archana R., T. Rajini, Jayanthi V, Prachikala, Prakash,
Suma, Jnanesh, Gangadhar, Betty.

Vydehi Institute Of Medical Sciences and Research Center,
Whitefield, Bangalore.

**32. Relation Of External Aperture Of Aqueduct Of
Vestibule To Its Anatomical Landmarks.**

Prashant E. Natekar, Fatima M. De Souza

Goa Medical College, Bambolim, Goa

33. Unusual Origin Of Lateral Circumflex Femoral Artery

Balachandra N., Prakash B.S, Padmalatha.K, B R Ramesh

Dr. B. R. Ambedkar Medical College, K.G.Halli, Bengaluru,
Karnataka

**34. Morphological Variations Of Suprascapular Notch
And Its Relevance**

Major VDS Jamwal, Lt Col. R. Bhatnagar

Armed Forces Medical College. Wanowadi Pune

35. Anencephaly – A Case Report

Debabani Bora, H Bayan, K.L. Talukdar

Gauhati Medical College, Guwahati

36. Morphological Variations Of Liver.

Vaibhav V. Phad, Nita Gathe, M. A. Kathole, R. N.

Ramteerthakar, R. A. Joshi, D. S. Joshi.

Govt. Medical College, Miraj, Maharashtra.

**37. Presence of Bilateral Median Artery in Forearm and
Completing the Superficial Palmar Arch**

Prathap Kumar. J., Prakash. B. S, Padmalatha. K,
Mamatha. Y, B. R. Ramesh.

Dr. B. R. Ambedkar Medical College, K.G.Halli, Bengaluru,
Karnataka.

**38. Higher And Bulkier Origin Of Lumbricals In The
Carpal Tunnel: Predisposing Factor For Carpal Tunnel
Syndrome?**

Jyothi N Nayak, Shakunthala R Pai, Kumar M R Bhat

Kasturba Medical College, Manipal University, Manipal

**39. Variable Branching Patterns Of Right And Left
Internal And External Iliac Arteries And Its Clinical
Significance**

Muktyaz Hussein, Nema Usman, Mahboobul Haque, Amit
K R Singh.

Shri Ram Murti Smarak Institute of Medical Sciences
Bhojipura Bareilly U.P.

40. Accessory Renal Artery

Archana Shrihari Bidwe, Vaishali Bhagwat, B. H. Bahetee

S. R. T. R. Medical College, Ambajogai, Dist. Beed,
Maharashtra.

Posters Presented during the 57th National Conference of Anatomical Society of India,
2009 held at KLE University's Jawaharlal Nehru Medical College, Belgaum.

41. Absence Of Palmaris Longus – A Case Report

Mamatha Y, Balachandra N, B. R. Ramesh
Dr. B. R. Ambedkar Medical College, K.G.Halli, Bengaluru,
Karnataka.

42.Exomphalos Major – A Case Report

Mehera Bhoir
T. N. Medical College & B. Y. L. Nair Ch. Hospital, Mumbai

43. Thoraco Abdominophagus - A Case Report

Yuvaraj J Bhosale, Lakshmi Rajgopal, Manu Kothari
Seth G S Medical College, Parel, Mumbai

44.Bicipital Rib – A Case Report

Padmalatha K, Prakash B S, B. R. Ramesh
Dr. B. R. Ambedkar Medical College, K.G.Halli,
Bengaluru,Karnataka

**45.Congenital Abnormal Enlargement of Median Nerve
– A Rare Case Study**

Santhosh Kumar Mulage, V. S .Shirol *, P. S.Jevoor *, S.
P. Desai *
Govt Medical collage, Raichur, * JN Medical Collage ,
Belgaum

46.Right Trigone Of The Heart

Kishor .D. Khushale, M.L.Kothari, Lopa Mehta
Seth GS Medical College, Parel, Mumbai

**47. Dystrophic Calcified Mass In The Muscle - A
Case Report.**

M. V. Ravishankar, P. S. Jevoor, P. R. Malur, V. S. Shirol
J.N.Medical College, Belgaum.

**48. Lateral Circumflex Femoral Artery In Routine
Dissection**

Gayatri .N, Kalpana Sharma, D. Suseelamma
Kamineni Institute of Medical Sciences, Narketpally,
Nalgonda (Dist.) A.P

49. Monochorionic Double Amniotic Placenta

K. Gangadhara Kumar, P. Sathyavathi Devi, C. Kishan
Reddy, M.J. Phukon, Rupshikha Dutta
Prathema Inst. of Med. Sc., Karimanagar, A.P.

50.Musculus Sternalis – A Case Report.

Sandhya B, Padmalatha K, B. R. Ramesh
Dr. B. R. Ambedkar Medical College, K.G.Halli, Bengaluru,
Karnataka.

**51.Communication Between Median Nerve &
Musculocutaneous Nerve In Arm - A Report Of Three
Cases**

Sandhya B, Prakash B S, B. R. Ramesh
Dr. B. R. Ambedkar Medical College, K.G.Halli, Bengaluru,
Karnataka.

**52.Unusual Insertion Of The Coracobrachialis Muscle
To The Medial Epicondyle Which Is Tendinous Along
With Normal Anatomical Muscular Insertion.**

J.Anat. Soc. India 59(1) 140-143 (2010)

Shital Maske, Shubhangi Ramesh Mutyal, Nutan Mandke,
Anjali Patil, Y.R. Kulkarni,
Sheetal Joshi.
B.J. Med. College, Pune.

**53.Variation In The Origin Of Radial Artery - A Case
Report.**

Rajat Subhra Das.
Agartala Govt. Medical College, P.O. Kunjaban, Agartala,
Tripura.

54.Lobus Azygos Pulmonis Dextri – A Case Report

Mohan B. Angadi, Lt Col Aseem Tandon
Armed Forces Medical College. Wanowadi Pune.

55.Anomalous Circle Of Willis

Vanitha, Venkata Ramana*, Bhagath Kumar P, Kumar M
R Bhat
Kasturba Medical College, Manipal University, *Manipal-
Melaka Medical College, Manipal

**56.Morphometric Study Of Changes In Anterior
Fontanelle Area With Gestational Age In Human
Fetuses.**

Nema Usman, Muktyaz Hussein, Rakesh Gupta*, Arjita
Srivastava
Shri Ram Murti Smarak Institute of Medical Sciences
Bhojipura Bareilly U.P.
*Rohil Khand Medical College Bareilly U.P.

**57. Anomalous Muscle In The Sole Of Foot- A Case
Report**

Patil A. R., Joshi D.S, Katti A.S.
Govt. Medical College, Miraj

**58.Congenital Radioulnar Synostosis And Its
Embryological Correlation And Functional Assessment
– A Case Report**

Bhatt C R, Mehta C D
Govt. Medical College, Surat.

59. Thoracophagus - A Case Report

Sangamesh S. Rakaraddi, V. S. Shirol, P. S. Jevoor, S .P.
Desai, M. V. Ravishankar.
J N Medical College, Belgaum.

**60.Variation Of Lateral Circumflex Femoral Artery - A
Case Report**

Asharani S.K., N.M. Shama Sundar, C. M. Nanjaiah, G.
Saraswathi
JSS Medical College, Mysore

**61. A Variant Branching Pattern of Median Nerve in Arm
A D Kannamwar**, G L Maske, S J Kakde, P B Bokariya, A
M Tarnekar, I V Ingole.

Mahatma Gandhi Institute Of Medical Sciences Sevagram,
Wardha (M.S).

**62. Anomalous Branching Pattern Of The Ulnar Artery
In The Cubital Fossa & Persistent Large Median
Artery To Form Incomplete Superficial Palmar Arch**

Sushma R K, Shakunthala R Pai, Kumar M R Bhat*
Kasturba Medical College, Manipal University, Manipal

**63. Accessory Brachialis Muscle Associated With High
Division Of Brachial Artery**

Ishwar B Bagoji, Susie David, Ashwin Krishnamurthy,
Soubhagya R Nayak, Latha V Prabhu
Kasturba Medical College, Bejai, Mangalore

**64. Marginal Mandibular Branch Of The Facial Nerve
And Its Clinical Implications**

Nandini de Almeida, P.E. Natekar
Goa Medical College, Bambolim – Goa

65. Working Model of Larynx

Mukesh Singla, Rashmi Ghai, Satyam Khare
Subharti Medical College, Meerut.



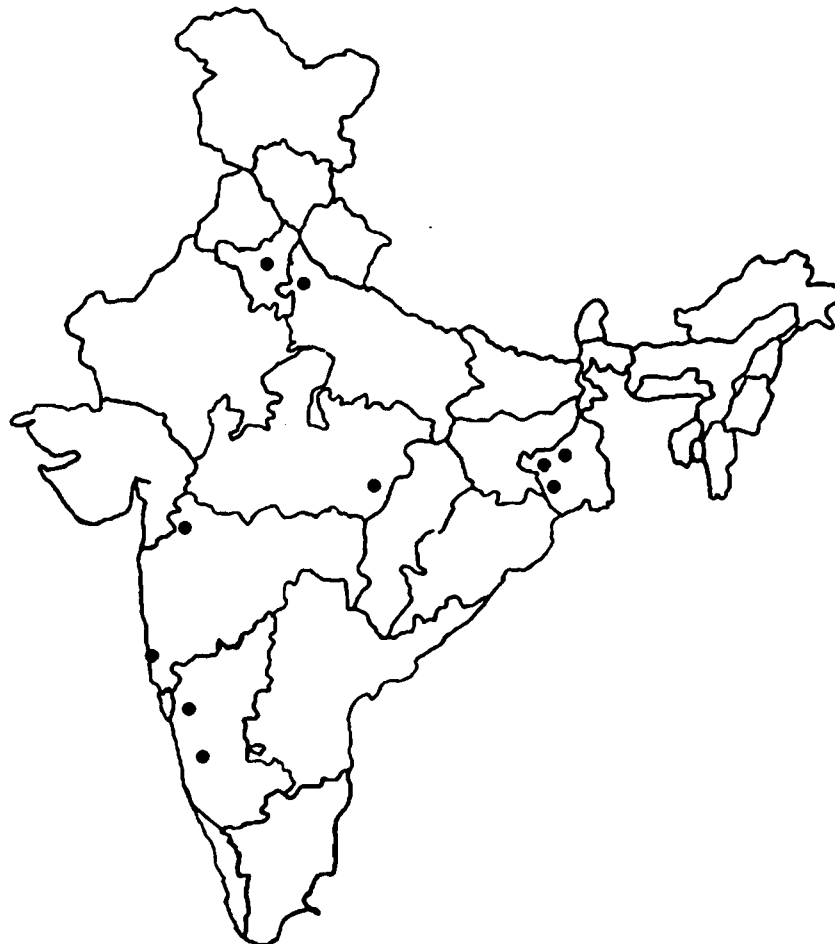

● Places of Published Articles